



PATIENT

Boba Peroza

SPECIES

Canine

BREED

Poodle

SEX

MN

AGE

7 years

WEIGHT

21 kg

INTERPRETED BY

Remo Lobetti, BVSc,
MMedVet (Med), PhD,
Dipl. ECVIM

IMAGING PERFORMED BY

Seth Mitchel, DVM

HOSPITAL NAME

Treasure Coast Animal
Emergency

REFERRING VET

Dr Cail

INVOICE

303216

DATE

8/19/22

PRESENTING CLINICAL SIGNS

History: N/A.

Physical Examination: N/A.

Urinalysis: N/A

CBC: N/A.

Serum Biochemistry: N/A.

Radiographic Findings: N/A.

ULTRASONOGRAPHIC EXAMINATION OF THE ABDOMEN

Urinary System

Full urinary bladder with a normal thickness and appearance of the wall. Normal anechoic urine with no sediment or uroliths evident.

Normal trigone area, proximal urethra, and iliac blood vessels.

Normal iliac lymph nodes. Ureters not visualized.

Normal renal size (left 6.4 cm, right 6.6 cm), echogenic appearance, cortico-medullary differentiation, pelvis, and capsule.

Reproductive System

Small hypoechogenic prostate (0.8 cm).

Adrenal Glands

Normal shape, echogenic appearance, position, and size. Left 0.59 cm.

Spleen

Normal size and echogenic appearance. Smooth homogenous parenchyma, smooth curvilinear capsule, and normal vasculature. Focal hypoechogenic parenchymal nodule (0.5 cm) in the body of the spleen. No evidence of inflammatory, neoplastic, infarction, or infiltrative changes noted.

Liver

Normal size, echogenic appearance, portal markings, and curvilinear capsule. No nodules or masses evident. Small gall bladder containing normal anechoic bile. Normal thickness and echogenic appearance of the gall bladder wall. Normal bile duct.



PATIENT

Boba Peroza

SPECIES

Canine

BREED

Poodle

SEX

MN

AGE

7 years

WEIGHT

21 kg

INTERPRETED BY

Remo Lobetti, BVSc,
MMedVet (Med), PhD,
Dipl. ECVIM

IMAGING PERFORMED BY

Seth Mitchel, DVM

HOSPITAL NAME

Treasure Coast Animal
Emergency

REFERRING VET

Dr Cail

INVOICE

303216

DATE

8/19/22

Gastrointestinal

Segmental thickening of the duodenum (0.66 cm), small intestine (0.49 cm), and colon (0.33 cm) with no loss of layering. Gas and ingesta dilated intestinal loops, fecal material within the colon. Normal appearance of the stomach and ileo-cecal junction.

Pancreas

Normal size and echogenic appearance. Normal echogenic appearance of the mesentery and fat surrounding the pancreas.

Free Abdomen

Normal mesenteric lymph nodes (0.8 cm) with normal shape and echogenic appearance. No ascites.

ULTRASONOGRAPHIC FINDINGS

Primary findings:

- Enteropathy.

Secondary findings:

- Splenic nodule.

INTERPRETATION OF THE FINDINGS & FURTHER RECOMMENDATIONS

Etiologies for the enteropathy would be non-specific enteritis (viral, bacterial, protozoa, helminths, toxin, dietary indiscretion), inflammatory bowel disease, dietary hypersensitivity, and granulomatous enteritis.

Etiologies for the splenic nodule would be reactive hyperplasia, hematoma, abscess, granuloma, and neoplasia.

Further assessment needs to be based on presenting clinical signs but could include fecal analysis, cobalamin assay, and endoscopy of the upper GI tract with biopsies. Ultrasound monitoring and/or FNA cytology of the splenic nodule would also be recommended.

Specific therapy would be dependent on an etiological diagnosis.



PATIENT

Boba Peroza

SPECIES

Canine

BREED

Poodle

SEX

MN

AGE

7 years

WEIGHT

21 kg

INTERPRETED BY

Remo Lobetti, BVSc,
 MMedVet (Med), PhD,
 Dipl. ECVIM

IMAGING PERFORMED BY

Seth Mitchel, DVM

HOSPITAL NAME

Treasure Coast Animal
 Emergency

REFERRING VET

Dr Cail

INVOICE

303216

DATE

8/19/22

IMAGES

Small intestine





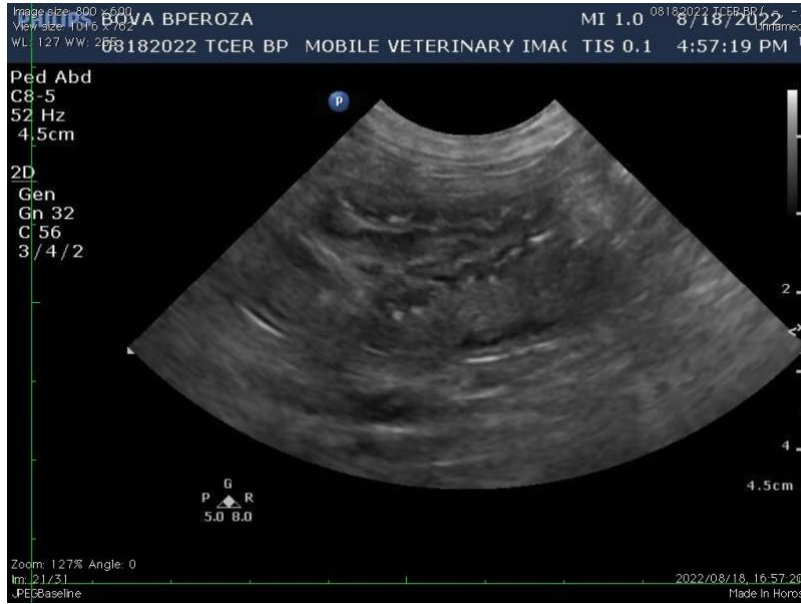

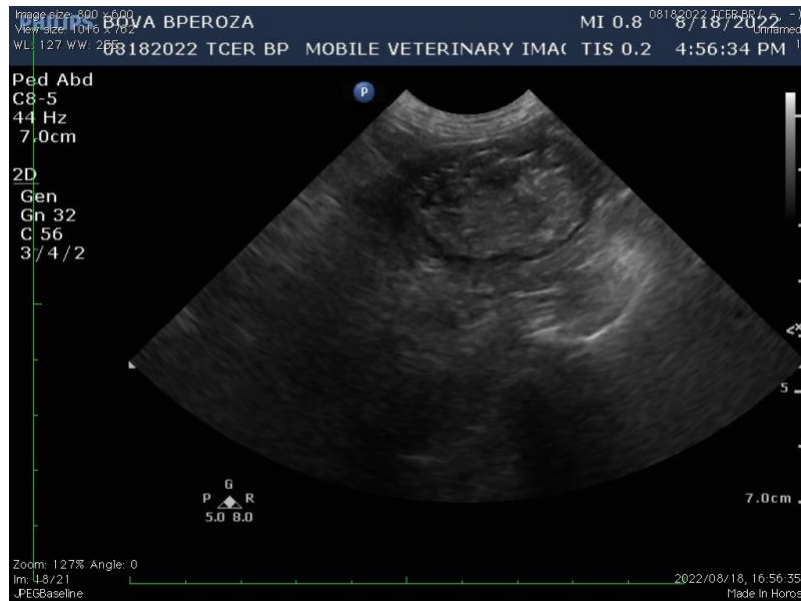

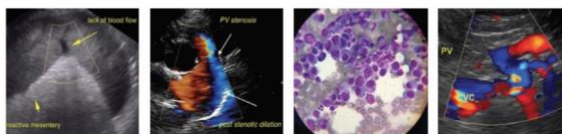

PATIENT

Boba Peroza

SPECIES

Canine

BREED

Poodle

SEX

MN

AGE

7 years

WEIGHT

21 kg

INTERPRETED BY

Remo Lobetti, BVSc,
 MMedVet (Med), PhD,
 Dipl. ECVIM

IMAGING PERFORMED BY

Seth Mitchel, DVM

HOSPITAL NAME

Treasure Coast Animal
 Emergency

REFERRING VET

Dr Cail

INVOICE

303216

DATE

8/19/22

Colon



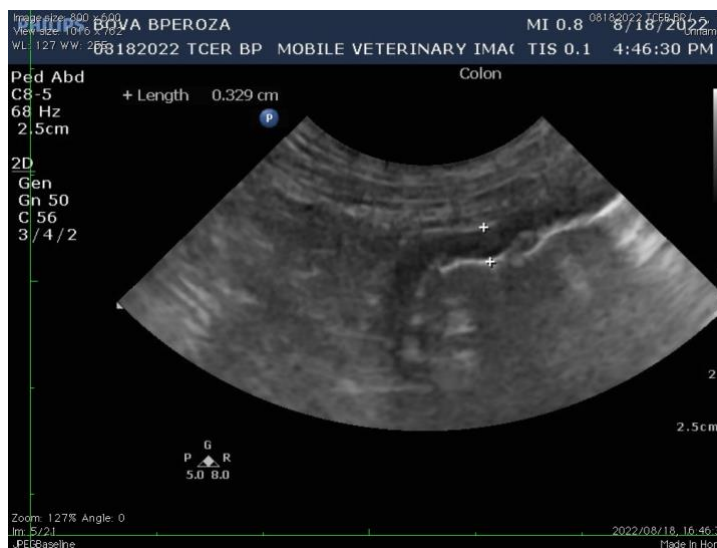

Spleen



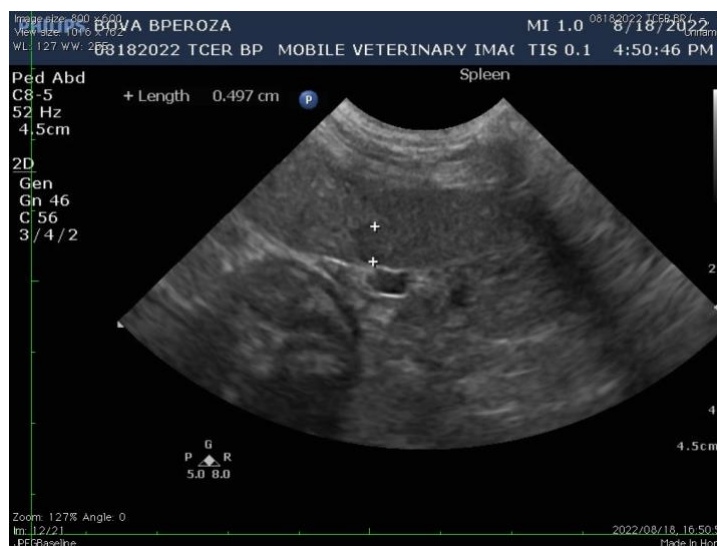

The information and recommendations provided are based on the images presented by the referring veterinarian. No evaluation can be communicated regarding pathology that was not visible in the image/video clips provided.

Thank you for this referral. If the clinical or image interpretation does not parallel your findings or if I can be of any further assistance please contact me.

Remo Lobetti, BVSc, MMedVet (Med), PhD, Dipl. ECVIM (Internal Medicine)
 rlobetti@mweb.co.za